402

Spindle cell carcinoma of the conjunctiva: A rare entity

Muge Coban-Karatas, Nebil Bal¹, Rana Altan-Yaycioğlu, Aysen Terzi¹

An 85-year-old male presented with painless bulging lesion over the cornea. Clinical history, diagnostic imaging studies, and histopathologic sections were evaluated. The patient clinically displayed an vascularized conjunctival lesion located at the superior bulbar conjunctiva with extension onto cornea covering 2/3 of his pupillary aperture superiorly. His visual acuity was counting fingers at 4 m. The patient underwent a total excision of the lesion including conjunctival and corneal parts. Histopathologic evaluation revealed spindle cell carcinoma which involves the whole conjunctival squamous epithelium with significant polarity loss, nuclear enlargement with hyperchromasia and pleomorphism, and mitotic activity. Diagnosis of spindle cell carcinoma is challenging because of overlapping histopathological features with other spindle cell tumors. The detailed pathologic examination is very important for the decision of proper treatment.

Key words: Conjunctiva, spindle cell carcinoma, squamous epithelium

Spindle cell carcinoma is a rare and unusual biphasic malignant tumor, which involves sarcomatoid proliferation of pleomorphic spindle cells and squamous cell carcinoma (SCC). SCC, with the spindle cell component, is an uncommon phenomenon and a rare type of malignant tumor.^[1,2] Spindle

Access this article online	
Quick Response Code:	Website:
	www.ijo.in
	DOI: 10.4103/0301-4738.185630

Departments of Ophthalmology, and ¹Pathology, Baskent University Faculty of Medicine, Ankara, Turkey

Correspondence to: Dr. Muge-Coban Karatas, Department of Ophthalmology, Baskent University Faculty of Medicine, Ankara, Turkey. E-mail: bkaratas99@hotmail.com

Manuscript received: 14.10.15; Revision accepted: 14.03.16

cell carcinoma is a poorly differentiated variant of SCC that rarely occurs in the conjunctiva.^[3-7]

We aimed to present a case with conjunctival spindle cell carcinoma to emphasize the importance of detailed pathologic examination to differentiate the cell type for the decision of proper treatment. Informed consent was obtained from the patient.

Case Report

An 85-year-old male referred to our clinic with decreased vision in the right eye. He did not have any history of trauma and did not complain about pain. He described a pedunculated lesion without any ulceration, which grew slowly over 3 months. In his ophthalmologic examination, best-corrected visual acuity was counting fingers at 4 m in his right eye and 0.1 in his left eye. His intraocular pressure was 18 mmHg in both eyes. Anterior segment examination revealed a large vascularized lesion located in the superior bulbar conjunctiva with extension onto cornea closing 2/3 of the pupillary area [Fig. 1]. The left eye revealed no pathology in the anterior segment of the eye. Fundoscopic examination of the right eye could not be performed; on the left eye, optic nerve was pale. The patient underwent an excisional biopsy of the lesion removing the whole tumor in the conjunctiva as well as on the cornea and cryotherapy to the conjunctival margins.

Histopathologic evaluation revealed *in situ* carcinoma which holds the whole conjunctival squamous epithelium with significant polarity loss, nuclear enlargement with hyperchromasia and pleomorphism, and mitotic activity. The stroma was rich in atypical cells forming herds and bundles of spindle or epithelioid cells, with hyperchromatic nuclei and pleomorphism mixed with inflammatory cells [Fig. 2]. In immunohistochemical staining, atypical stromal cells were stained positive with vimentin, pancytokeratin (cytokeratin AE1/ AE3), epithelial membrane antigen (EMA), smooth muscle actin (SMA), CD99, p63, and calponin and were stained negative with caldesmon and MyoD1. Positivity of EMA and pancytokeratin

This is an open access article distributed under the terms of the Creative Commons Attribution-NonCommercial-ShareAlike 3.0 License, which allows others to remix, tweak, and build upon the work non-commercially, as long as the author is credited and the new creations are licensed under the identical terms.

For reprints contact: reprints@medknow.com

Cite this article as: Coban-Karatas M, Bal N, Altan-Yaycioğlu R, Terzi A. Spindle cell carcinoma of the conjunctiva: A rare entity. Indian J Ophthalmol 2016;64:402-4.

May 2016

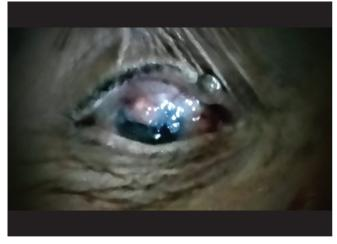

Figure 1: Clinical picture of a large vascularized lesion located in superior bulbar conjunctiva with extension onto the cornea

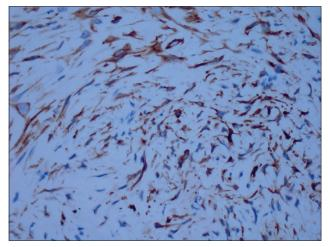

Figure 3: Pancytokeratin positivity in atypical spindle-shaped and epithelioid cells infiltrating the stroma (pancytokeratin, \times 400)

revealed the epithelial origin of the tumor [Fig. 3]. In addition, p63 positivity is indicated the squamous differentiation. Vimentin, SMA, and calponin positivity proved the sarcomatous component with myoepithelial differentiation [Fig. 4].

Because of the malignant potential of the lesion, an orbital magnetic resonance imaging was taken, which showed no posterior and orbital extension.

In his medical history, our patient had a nonmetastatic carcinomatous gingival lesion for which he had received radiotherapy 4 years ago. However, his conjunctival lesion was accepted as primary because the new lesion was far from the radiotherapy treatment area and *in situ* carcinoma was detected in the superficial epithelium.

After surgical excision, his vision improved to 0.2. He was referred to the oncology department for further evaluation. Unfortunately, the patient lost to follow-up. Contact with a relative revealed that he was taking home care because of severe senile health problems.

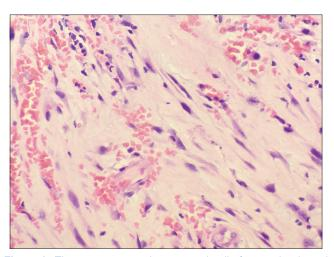

Figure 2: The stroma was rich in atypical cells forming herds and bundles of spindle or epithelioid cells with hyperchromatic nuclei and pleomorphism (H and E, \times 40)

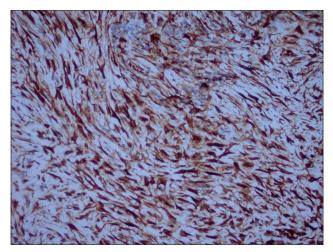

Figure 4: Calponin positivity in atypical spindle-shaped and epithelioid cells infiltrating the stroma (calponin, \times 200)

Discussion

SCC of the conjunctiva is a rare malignancy; however, it is reported to be the most common malignant tumor of the ocular surface.^[8] SCC has the potential to penetrate the corneoscleral lamella into the anterior chamber and can breach the orbital septum to invade the soft tissues of the orbit, sinuses, and brain. These tumors may metastasize via lymphatics or blood during the disease.^[9] Surgical excision with or without cryotherapy and radiotherapy remains the widely accepted treatment for SCC of the conjunctiva.^[9,10]

Spindle cell carcinoma of the conjunctiva is relatively rare, with only a few cases reported in literature.^[3-7] Cervantes *et al.* reported a total of 287 cases of SCC of the conjunctiva, in which only two cases were documented as spindle cell carcinoma.^[11] Spindle cell carcinoma is a poorly differentiated variant of SCC which is considered to be more aggressive and can also affect the progress and outcome of the disease. 404

Conclusion

Because of their possible aggressive behavior, conjunctival malignancies are known to be sight- and life-threatening.^[9] The detailed pathologic examination is very important to differentiate the cell type for the decision of proper treatment.

Financial support and sponsorship Nil.

Conflicts of interest

There are no conflicts of interest.

References

- 1. Zheng Y, Xiao M, Tang J. Clinicopathological and immunohistochemical analysis of spindle cell carcinoma of the larynx or hypopharynx: A report of three cases. Oncol Lett 2014;8:748-52.
- Torenbeek R, Hermsen MA, Meijer GA, Baak JP, Meijer CJ. Analysis by comparative genomic hybridization of epithelial and spindle cell components in sarcomatoid carcinoma and carcinosarcoma: Histogenetic aspects. J Pathol 1999;189:338-43.
- 3. Cohen BH, Green WR, Iliff NT, Taxy JB, Schwab LT,

de la Cruz Z. Spindle cell carcinoma of the conjunctiva. Arch Ophthalmol 1980;98:1809-13.

- 4. Huntington AC, Langloss JM, Hidayat AA. Spindle cell carcinoma of the conjunctiva. An immunohistochemical and ultrastructural study of six cases. Ophthalmology 1990;97:711-7.
- Ni C, Guo BK. Histological types of spindle cell carcinoma of the cornea and conjunctiva. A clinicopathologic report of 8 patients with ultrastructural and immunohistochemical findings in three tumors. Chin Med J (Engl) 1990;103:915-20.
- 6. Schubert HD, Farris RL, Green WR. Spindle cell carcinoma of the conjunctiva. Graefes Arch Clin Exp Ophthalmol 1995;233:52-3.
- Slusker-Shternfeld I, Syed NA, Sires BA. Invasive spindle cell carcinoma of the conjunctiva. Arch Ophthalmol 1997;115:288-9.
- Sun EC, Fears TR, Goedert JJ. Epidemiology of squamous cell conjunctival cancer. Cancer Epidemiol Biomarkers Prev 1997;6:73-7.
- 9. Shields CL, Shields JA. Tumors of the conjunctiva and cornea. Surv Ophthalmol 2004;49:3-24.
- Miller CV, Wolf A, Klingenstein A, Decker C, Garip A, Kampik A, et al. Clinical outcome of advanced squamous cell carcinoma of the conjunctiva. Eye (Lond) 2014;28:962-7.
- 11. Cervantes G, Rodríguez AA Jr., Leal AG. Squamous cell carcinoma of the conjunctiva: Clinicopathological features in 287 cases. Can J Ophthalmol 2002;37:14-9.